

MRI Hip

Updated 06/10/21

Reviewed 06/06/26

For an order for without and with IV imaging, please confirm that the exam is not for tumor or arthrogram before proceeding.

Use field-of-view (FOV) and angulations as in the images below (unless otherwise specified in protocol):

Go to MRIMaster.com for a guide of proper positioning.

Routine Hip:

Pulse Sequence	PACS Name	plane	fat sat	slice (mm)	gap (mm)	first slice	Field of View
T1	T1 COR	cor	no	5	1	front	whole pelvis
T1	T1 AX	ax	no	5	1	top	hip joint
T2	T2 FS AX	ax	yes	5	1	top	
STIR	STIR COR	cor	no	5	1.5	front	
T1	T1 SAG	sag	no	4.5	1	left	
T2	T2 FS SAG	sag	yes	4.5	1	left	

CONTRAST - 2 mL/sec standard dose gadolinium (0.2 mL/kg Clariscan or 0.1 mL/kg Gadavist) followed by 20 mL saline flush.

T1	T1 FS POST AX	ax	yes	5	1	top	hip joint
T1	T1 FS POST SAG	sag	yes	4.5	1	left	
T1	T1 FS POST COR	cor	yes	5	1.5	front	

MARS AND/OR PSEUDOTUMOR EVALUATION:

Pulse Sequence	PACS Name	plane	fat sat	slice (mm)	gap (mm)	first slice	Field of View
T1	T1 COR	cor	no	5	1	front	whole pelvis
T1	T1 AX	ax	no	6	1.5	top	hip joint
T2	T2 AX	ax	no	6	1.5	top	
STIR	STIR AX	ax	no	6	1.5	top	
T1	T1 COR	cor	no	5	1	front	
T2	T2 COR	cor	no	5	1	front	
PD	PD SAG	sag	no	5	1	left	

CONTRAST - 2 mL/sec standard dose gadolinium (0.2 mL/kg Clariscan or 0.1 mL/kg Gadavist) followed by 20 mL saline flush.

T1	T1 POST AX	ax	no	6	1.5	top	hip joint
T1	T1 POST COR	cor	no	5	1	and	
T1	T1 POST SAG	sag	no	4	0.5	left	

RECON (for MARS):

axial and coronal subtractions

MRI Hip



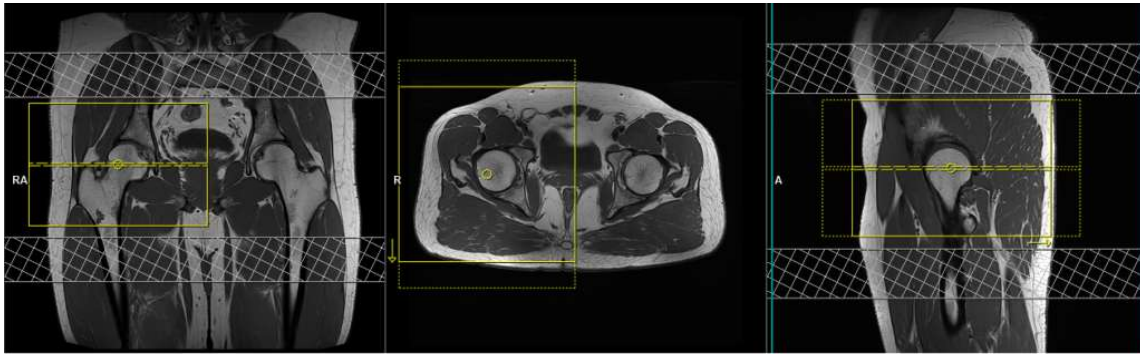

axial FOV and angulation (horizontal across the femoral heads in the coronal plane)



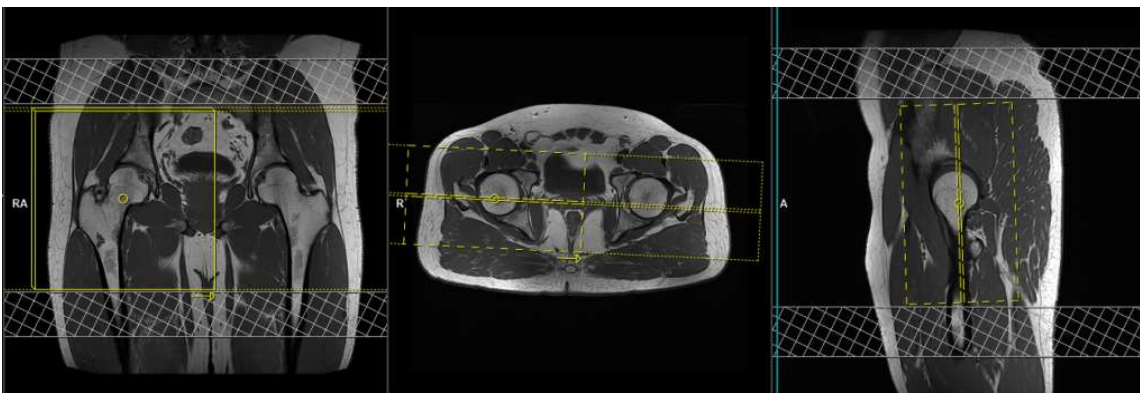

hip coronal FOV and angulation (perpendicular to the acetabulum in the axial plane)



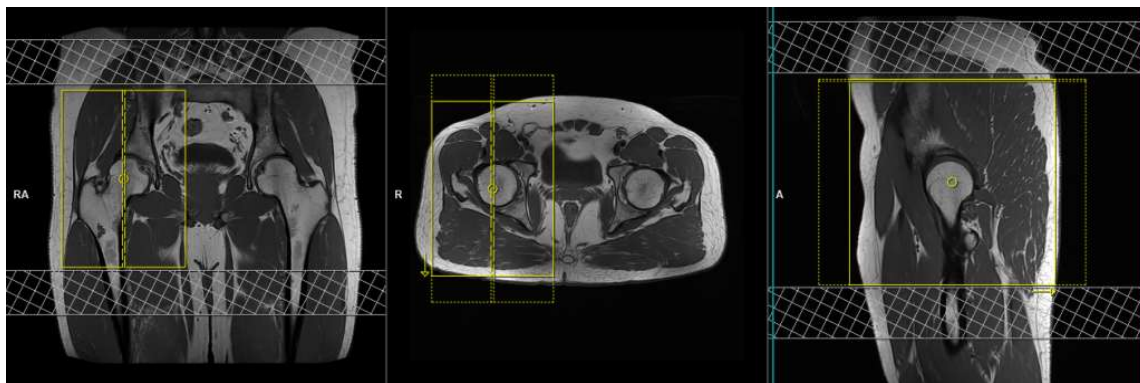

hip sagittal FOV and angulation (parallel across the femoral heads in the coronal plane)